Figure 1 – Venous Dermatitis / Leg Ulcers





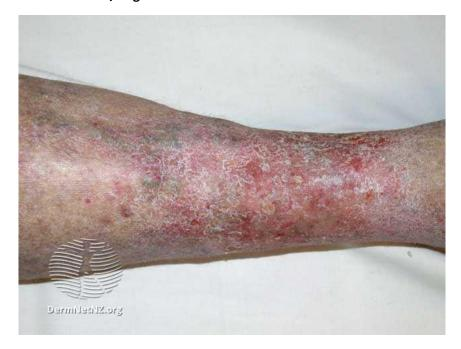

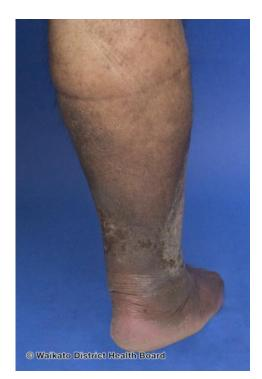

Copyright DermNetNZ.org and Waikato District Health Board